

© Copyright by PTEiDD 2023 redakcja@pediatricendocrinology.pl www.pediatricendocrinology.pl www.pteidd.pl

Adrenocortical carcinoma – 12-year observation period in a single centre. Case report with literature review

Rak kory nadnerczy – 12-letni okres obserwacji w jednym ośrodku. Opis przypadku i przegląd literatury

¹Patrycja Dasiewicz, ¹Elżbieta Moszczyńska, ²Danuta Perek, ³Dariusz Polnik, ⁴Maria Stepaniuk, ⁴Joanna Trubicka, ⁴Wiesława Grajkowska

¹Department of Endocrinology, Children's Memorial Health Institute, Warsaw, Poland ²Department of Oncology, Children's Memorial Health Institute, Warsaw, Poland ³Department of Surgery, Children's Memorial Health Institute, Warsaw, Poland ⁴Department of Pathology, Children's Memorial Health Institute, Warsaw, Poland

Abstract

Background: Adrenocortical carcinoma (ACC) accounts for 0.2% of childhood malignancies. The most common symptom in children is rapidly progressive androgenization. Herein, we report a case of a patient with symptoms of hypercortisolaemia and androgenization, who was diagnosed with ACC.

Case presentation: In a 10-year-old patient with ACC the course of the disease was complicated by 3 recurrences. She was treated with surgery, chemo-, and radiotherapy. Currently, 8 years after the end of treatment, there have been no signs of recurrence.

Conclusions: A patient after ACC treatment requires regular check-ups and long-term observation. Constant supervision enables early diagnosis of disease recurrence, and the use of treatment improves the prognosis.

Key words: adrenocortical carcinoma, adrenocortical tumour, mitotan.

Background

Adrenocortical carcinoma is a rare malignancy. In children, it accounts for 0.6% of tumours and 0.2% of malignancies. It accounts for 5% of all adrenocortical tumours [1–3]. The purpose of this article is to present the case of a 10-year-old female patient with symptoms of hypercortisolaemia and androgenization, who was diagnosed with ACC.

Case presentation

A 10-year-old girl, previously developing normally, was admitted to the Endocrinology Department because of symptoms of hypercortisolaemia and androgenization that had been present for about 5 months. Family history included ovarian cancer on the mother's side. On admission, she was found to have excess body weight (BMI 23 kg/m²), hirsutism (10 points on the Ferriman-Gallwey scale), acne, buffalo hump, excessive body fat, depressed mood, and apathy. Signs of puberty on the Tanner scale: thelarche II, pubarche III, and axillarche II. Tests revealed abnormal circadian rhythm of cortisol, elevated serum androgen levels, decreased ACTH (Table I), impaired glucose tolerance in

24-hour urine collection suggested an adrenocortical tumour producing excess cortisol and androgens (Table I, Fig. 1B). Computed tomography (CT) scan of the abdomen revealed a heterogeneous tumour of the left adrenal gland 96 imes 73 imes86 mm. The density in the pre-contrast agent phase was 39 jH, in the venous phase 53 iH, and in the late phase 66 iH (Fig. 1A). A left adrenalectomy (laparotomy) was performed. Macroscopically, a tumour of the left adrenal gland was found, covered by a capsule damaged over 5 cm. Histopathological examination showed: foci of necrosis (Fig. 1E), presence of mitoses (including atypical mitoses) (Fig. 1D), cells with features of nuclear pleomorphism, features of angioinvasion (Fig. 1K) and infiltration of the tumour capsule. Immunohistochemical examination showed positive Melan-A in neoplastic cells (Fig. 1J), negative immunoexpression for chromogranin A (Fig. 1G), synaptophysin (Fig. 1H), and proliferative index Ki67 of about 20% (Fig. 1I). A diagnosis of adrenocortical carcinoma was made (Fig. 1F). The modified Weiss score was 7 points. The patient was qualified for complementary chemotherapy: doxorubicin, etoposide, and cisplatin (for 4 months). The course of the disease was complicated by 3 recurrences (at age of: 11.2; 11.7; 13.7 years).

OGTT, and normal lipids. The result of the steroid profile in the

	Hesults at diagnosis	Post-surgery results	Recurrence I	Recurrence II	Recurrence III (mitotane, hydrocortisone)	Results at present	Reference range
Results of laboratory tests							
serum cortisol level [µg/dl] 08:00	26.6 10.6	0.32	7.6 •	6.2	1	5.0	5-20 / 1 8
morning ACTH level (08:00 h) [pg/ml]	0. 88. 80. 80.		4.91	1 1	I	80	10-60
DHEAs [ng/ml]	5033	15.4	2606	I	12.4	96.3	320-2480
Androstenedione [ng/dl]	419	\ 4	303	1	1	134	50-224
Testosterone [pg/ml]	794	< 29	500	1	1	266	11–139
Urinary steroid profile (24h) [ug/d]: 11-OHAN	3417.5	6 8	304.3	450.1	10.5	21.5	180–912
DHA	7093.7		1546.9	1461.1	0	1.3	73-559
5-AND	1376.3	34.8	170	174	0	6.5	16-180
16a-OHDHA	2679.5	0	431	1537.3	10.4	27.1	50-491
5-PT TLC	2226.6	00	936.5 200 6	955.2 128 0	۳ ۵	98.9 7. 1	80-390 20-72
THDOC	24.0	0.0	7.8	2.00.5	0.0	t. 0	< 16
THE	8116.6	3694.3	1135.8	3481.2	272	889.6	584-3960
HF	6313.6	3540.6	292	1205.6	331.1	878.6	317-2060
	369.9	63.7	38.6	81.4	55	37.4	17.4–114
	1045.2	80.5	54.6	116.1	133	41.2	8.6-52.4
	0000						

Table I. Results of laboratory tests, imaging scans, and treatment at diagnosis - recurrences and at present

Adrenocortical carcinoma – case raport Rak kory nadnerczy – opis przypadku

Table I. (cont.) Results of laboratory tests, imaging scans, and treatment at diagnosis - recurrences and at present

Results at diagnosis	Results at diagnosis	Post-surgery results	Recurrence I	Recurrence II	Recurrence III (mitotane, hydrocortisone)	Results at present	Reference range
Results of imaging tests							
Computer tomography (CT)							
Abdominal CT scan	Left adrenal tumour, 96 × 73 × 86 mm	Normal scan	Tumour in the area of the lower part of left kidney, $45 \times 47 \times 25 \text{ mm}$	Nodal recurrence- in the mesentery of the transverse	Normal scan	Normal scan	
Chest CT scan	Normal scan	Normal scan	Normal scan	A focal lesion of 7.5 mm in the right lung	In the middle part of the left lung a focal lesion of 9 mm	Normal scan	
Treatment	Adrenalectomy (laparotomy)		Surgical removal of the lesion (laparotomy)	Surgical removal of both lesions (thoracoscopy and laparotomy)	Surgical removal of the lesion (thoracoscopy)		
	Chemotherapy: doxorubicin, etoposide, cisplatin		Chemotherapy: etoposide, ifosfamide, cisplatin	Chemotherapy: etoposide, cisplatin, bleomycin/ doxorubicin,	Continuation of treatment with mitotane – until 15 years of age (3.5 years		
			Radiotherapy to the tumour bed- 5400 cGy	mitotane	of treatment)		

ACTH – adrenocorticotropic hormone; DHEAs – dehydroepiandrosterone sulphate; 11-OHAN – 11-hydroxy-androsterone; DHA –dehydroepiandrosterone; 5-AND –5 androsten-diol; 16a-OHDHA – 16 alfa-hydroxy-DHA; 5-PT – pregnantriol; THS – tetrahydro-11-deoxycortisol; THDOC- tetrahydro-11-deoxycorticosterone; THE – tetrahydro-cortisone; THF – tetrahydro-cortisol; E – free cortisone; F – free cortisol; F/E – free cortisol/free cortisone

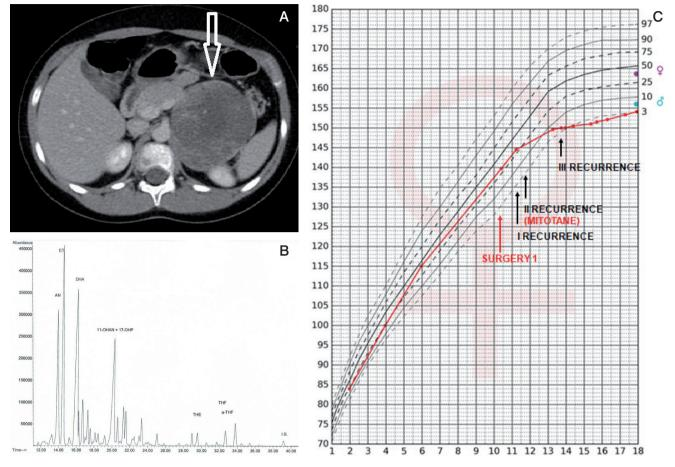

Figure 1. A) Computed tomography of the abdominal cavity demonstrating a tumour in the left adrenal cortex (size $96 \times 73 \times 86$ mm). B) Chromatogram of the urinary steroid profile (24 h) at diagnosis suggested an adrenocortical tumour producing excessive delta 5 androgen and cortisol metabolites of the steroid profile in the 24-hour urine collection. C) Patient's percentile grid with marked moments of surgery and recurrences. Final height at the 3^{rd} c.

The first recurrence was local (size $45 \times 47 \times 25$ mm), the second was in the mesenteric transverse colon and metastasized in the lower lobe of the right lung (size 7.5 mm), and the third was in the left lung (size 9 mm). Surgical treatment accompanied by chemotherapy (doxorubicin, etoposide, cisplatin, ifosfamide, fluorouracil) was used. At the first recurrence, radiation therapy was also used (5400 cGy to the tumour locus). At the second recurrence, mitotane was included in the treatment under serum level control (for 3 years). During mitotane treatment, the patient required hydrocortisone and levothyroxine substitution. The test result for *TP53* gene mutation was negative. The follow-up period is 12 years, with no biochemical or radiological features of recurrence for 8 years. Final height was at the 3rd centile, the normal course of sexual maturation, and menarche at 13 years (Fig. 1C).

Discussion

We present a case of adrenocortical carcinoma in a 10-yearold female patient, her 12-year follow-up in the Department of Endocrinology from 2010 to 2022, and a review of the literature on the above-mentioned diagnosis.

According to the International Paediatric Adrenocortical Tumour Registry (IPACTR), the median age at diagnosis of ACT is 3.2 years. Less than 15% of patients are older than 13 years at the time of diagnosis. The incidence of ACT is higher among girls than boys, with the overall female/male ratio being 1.6 : 1. However, the ratio ranged from 1.7 : 1 in the 0–3 years group to 6.2 : 1 in adolescents (\geq 13 years) [3].

Symptoms of androgen excess are the most common clinical manifestation of ACC in children, present in 60-80% of cases. They can occur alone or accompanied by clinical manifestations of overproduction of other adrenal cortical hormones, including glucocorticoids (as in the present case), aldosterone, or oestrogens. Overproduction of glucocorticoids alone occurs in 5–8% of patients, is relatively rare in young children, and is more common in adolescents. Primary hyperaldosteronism (Conn syndrome) and pure feminization occur very rarely, i.e. in less than 1% of patients [3].

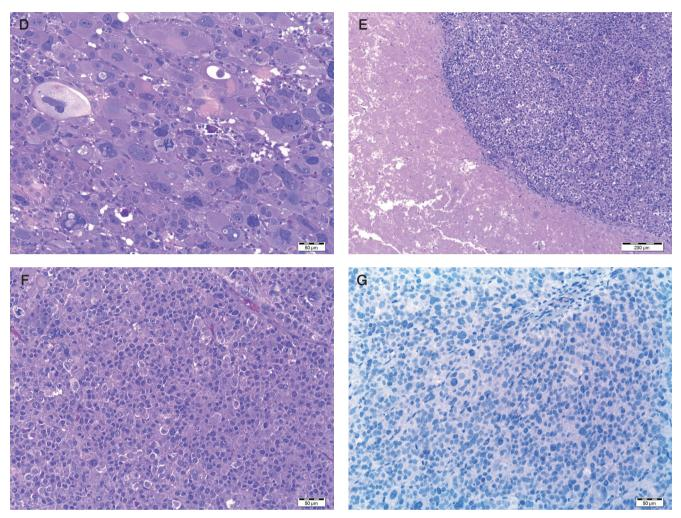

Figure 1. (cont.) D) Tumour composed of polymorphic cells which have abundant cytoplasm and large nucleus with features of anisokaryosis. Many mitotic figures are present. E) Cells with marked pleomorphism. Atypical mitotic figure is seen in central part. F) Neoplastic necrosis within the tumour area. G) Chromogranin negative stain.

The diagnosis of ACT is based on laboratory tests, which include serum levels of cortisol daily (i.e. 8:00 a.m. and 00:00 a.m.), ACTH, DHEAs, testosterone, androstenedione, 17-hydroxyprogesterone (17OHP), oestradiol (E2), aldosterone, renin, and steroid profile in daily urine collection. These tests should be performed both when ACT is suspected and as monitoring for possible recurrence. Dexamethasone inhibition tests are also performed. When ACT is found, to exclude pheochromocytoma, testing of serum catecholamines and catecholamines, and their metabolites in the 24-hour urine collection, should be performed. In the present case, laboratory results indicated mixed ACT secreting excess androgens and cortisol (Table I). On the CT scan our patient's tumour had features of potential malignancy: diameter greater than 5 cm, irregular shape, high densitometry and contrast enhancement, and delayed contrast washout [2, 4].

The diagnosis of ACC is made based on histological examination of surgically obtained tissue. The modified Weiss score is the most commonly used in paediatric practice, which includes criteria such as the presence of 25% or fewer cells with bright cytoplasm, mitotic index > 5/50 HPF, atypical mitoses, necrosis, and infiltration of the tumour capsule. Malignancy is indicated by a score of 3 or more points (the first 2 criteria are scored at 2 points each). In the presented case, the score on the aforementioned scale was the maximum, i.e. 7 points. This score indicated a malignant tumour. An immunohistochemical examination is also important. The Ki-67 expression above 10% indicates a malignant lesion and has the greatest prognostic significance of all stains. Chromogranin A expression in neoplastic cells is of greatest use in differentiating between tumours of cortical and medullary origin; it shows a positive response in 100% of adrenal paraganglioma (pheochromocytoma). Markers typical of adrenocortical tumours are inhibin, Melan-A, and calretinin (they may show a positive reaction also in a small group of pheochromocytoma tumours) [5, 6].

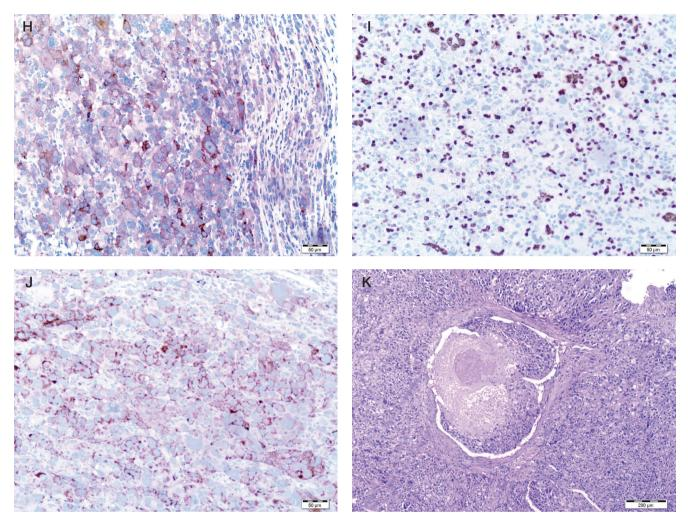

Figure 1. (cont.) H) Synaptophysin positive stain in cytoplasm of neoplastic cells. I) Ki 67 positive stain in more than 20% of neoplastic cells. J) Melan-A positive stain in cytoplasm of neoplastic cells. K) Thrombus composed of fibrin and neoplastic cells inside the lumen of vessel. Neoplastic cells adhere to the vessel wall.

The result of the immunohistochemical examination in our patient indicated a malignant lesion in the adrenal cortex: positive Melan-A neoplastic cells, negative for chromogranin A and synaptophysin, and Ki67 proliferative index of about 20%. The stage of the tumour is most often determined by the ENSAT (European Network for the Study of Adrenal Tumours) classification; our patient had stage IV disease, a tumour with distant metastases.

The most common locations for metastasis of adrenocortical cancer are liver (73%), lungs (69%), and lymph nodes (27%). Therefore, at the time of diagnosis and during follow-up, chest imaging should be performed in addition to abdominal imaging.

The basis of treatment and the most important factor in improving the prognosis is radical surgical treatment. The most common complementary treatment in children is chemotherapy consisting of a combination of cisplatin and doxorubicin with or without etoposide, administered with mitotane. Mitotane is an insecticide derivative that causes necrosis of the adrenal cortex. A response to mitotane is achieved in 15–60% of treated adult patients; in children such data are not known. According to data from the Mayo Clinic, USA between 1950 and 2017, of 41 patients under the age of 21 years, 20 were treated with mitotane: 15 died of the disease, one achieved complete remission, and the results of 4 patients are unknown [7]. Zancanella analysed a group of 11 children aged from 2 to 11 years, of whom 10 had confirmed *TP53* gene mutation; complete remission was achieved in 2 patients [8].

Mitotane treatment can cause several side effects (usually with toxic levels of the drug in the blood, i.e. > 20 mg/l), as can be observed in the case of our patient. These include a state of functional adrenal insufficiency which requires steroid hormone substitution. Hypothyroidism can also result, requiring treatment with levothyroxine preparation. Another important

disadvantage of mitotane treatment is that it significantly alters the metabolism of steroid hormones, and tests of serum androgens and their metabolites in urinary steroid profile cannot be used as markers of tumour recurrence. This can be seen in the case of the third recurrence in our patient (Table I). Of the patient's other side effects, gastrointestinal disorders and paraesthesia were also observed (Fig. 1C).

In the present case, there are many adverse prognostic factors in addition to those previously mentioned: radiological, histopathological and immunohistochemical, age at diagnosis > 4 years, tumour producing excess glucocorticoids and stage IV disease. A germline mutation of the *TP53* gene is also an important factor for a worse prognosis. Most patients with Li-Fraumeni syndrome (about 80%), a rare autosomal dominantly inherited cancer predisposition syndrome, have it. This muta-

References

- Libé R. Adrenocortical carcinoma (ACC): diagnosis, prognosis, and treatment. Front Cell Dev Biol 2015; 3: 45. doi: 10.3389/fcell.2015. 00045.
- Bednarczuk T, Bolanowski M, Sworczak K, et al. Adrenal incidentaloma in adults – management recommendations by the Polish Society of Endocrinology. Endokrynol Pol 2016; 67: 234–258. doi: 10.5603/EP.a2016.0039.
- Ribeiro R, Rodriguez-Galindo C, Pinto E, et al. Uncommon Adrenal Tumors in Children and Adolescents. Textbook of Uncommon Cancer. Fifth Edition. 2017. Available at: https://doi.org/10.1002/ 9781119196235.ch77.
- Young WF Jr. Clinical practice. The incidentally discovered adrenal mass. N Engl J Med 2007; 356: 601–610. doi: 10.1056/NEJMcp065470.
- Dworakowska D, Drabarek A, Wenzel I, et al. Adrenocortical cancer (ACC) - literature overview and own experience. Endokrynol Pol 2014; 65: 492–502. doi: 10.5603/EP.2014.0069.

tion is found in 50-60% of young children with ACT [3]. The result of the aforementioned test in our patient was negative.

According to IPACTR data, the survival rate at 2 years and 5 months of follow-up was 61.8%, and the 5-year estimated survival time was 54.7% [8]. According to data presented in the SEER (Surveillance, Epidemiology, and End Results) program established by the National Cancer Institute in the US, the overall 5-year survival rate for patients less than 4 years old was 91.1%. This rate decreases significantly for the group of patients aged 5–19 years and is 29.8% [3, 7, 9].

Based on the presented case, we can see how important it is for patients with ACC to perform frequent follow-up examinations. This allows for faster diagnosis of disease recurrence, the inclusion of appropriate treatment, and improvement of prognosis.

- Pinto EM, Rodriguez-Galindo C, Pounds SB, et al. Identification of Clinical and Biologic Correlates Associated With Outcome in Children With Adrenocortical Tumors Without Germline TP53 Mutations: A St Jude Adrenocortical Tumor Registry and Children's Oncology Group Study. J Clin Oncol 2017; 35: 3956–3963. doi: 10.1200/JCO.2017.74.2460.
- Gupta N, Rivera M, Novotny P, et al. Adrenocortical Carcinoma in Children: A Clinicopathological Analysis of 41 Patients at the Mayo Clinic from 1950 to 2017. Horm Res Paediatr 2018; 90: 8–18. doi: 10.1159/000488855.
- Zancanella P, Pianovski MA, Oliveira BH, et al. Mitotane associated with cisplatin, etoposide, and doxorubicin in advanced childhood adrenocortical carcinoma: mitotane monitoring and tumor regression. J Pediatr Hematol Oncol 2006; 28: 513–524. doi: 10.1097/01. mph.0000212965.52759.1c.
- McAteer JP, Huaco JA, Gow KW. Predictors of survival in pediatric adrenocortical carcinoma: a Surveillance, Epidemiology, and End Results (SEER) program study. J Pediatr Surg 2013; 48: 1025–1031. doi: 10.1016/j.jpedsurg.2013.02.017.